## Basic Concepts in Dysmorphology

### Samia Temtamy\* & Mona Aglan\*\*

\*Professor of Human Genetics \*\*Professor of Clinical Genetics Human Genetics & Genome Research Division National Research Centre, Cairo, Egypt

### Outline

- Definition of dysmorphology
- Definition of terms routinely used in the description of birth defects
- Impact of malformations
- The difference between major & minor anomalies
- Approach to a dysmorphic individual:
  - Suspicion & analysis
  - Systematic physical examination
  - Confirmation of diagnosis
  - Intervention
- Summary

### **Definition of dysmorphology**

- The term "dysmorphology" was first coined by Dr. David Smith, USA in 1960s.
- It implies study of human congenital defects and abnormalities of body structure that originate before birth.
- The term "dysmorphic" is used to describe individuals whose physical features are not usually found in other individuals with the same age or ethnic background.
- "Dys" (Greek)=disordered or abnormal and "Morph"=shape

# Definition of terms routinely used in the description of birth defects

- <u>A malformation / anomaly</u>: is a primary defect where there is a basic alteration of structure, usually occurring before 10 weeks of gestation.
- Examples: cleft palate, anencephaly, agenesis of limb or part of a limb.

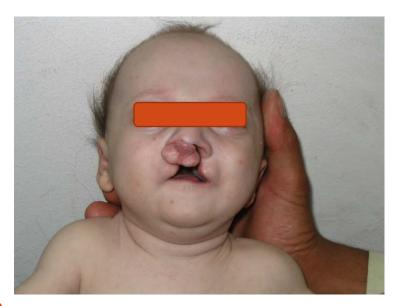

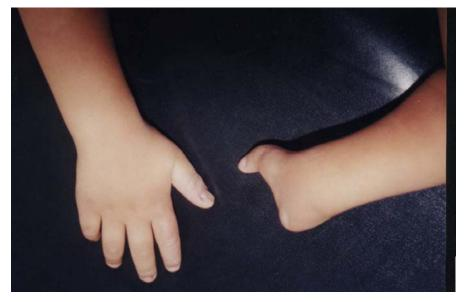

Absence of digits (ectrodactyly)

Cleft lip & palate

- <u>Malformation Sequence</u>: A pattern of multiple defects resulting from a single primary malformation.
- For example: talipes and hydrocephalus can result from a lumbar neural tube defect.

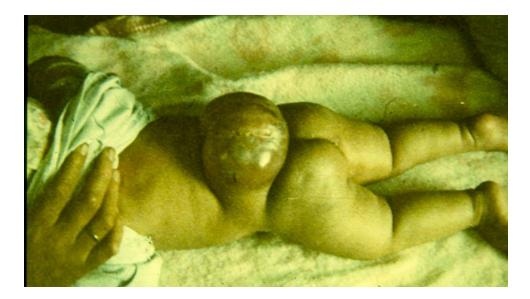

Lumbar myelomeningeocele

- <u>Malformation Syndrome</u>: A pattern of features, often with an underlying cause, that arises from several different errors in morphogenesis.
- "Syndrome" from the Greek "running together".

### • Causes of syndromes:

- Single gene disorders (e.g. Apert syndrome)
- Chromosomal disorders (e.g. Down syndrome)
- Microdeletion syndromes (e.g. Prader-Willi syndrome)
- Polygenic disorders (e.g. club foot)
- Environmental causes (Teratogenesis) (e.g. Rubella, congenital viral infection, infant of diabetic mother)

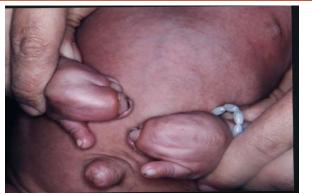

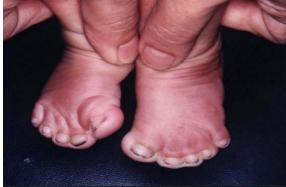

Hands & feet of a patient with Apert syndrome

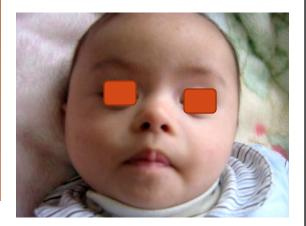

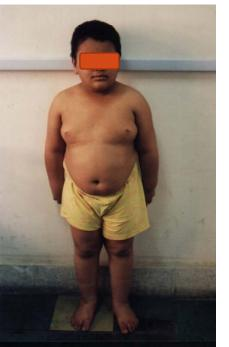

Prader-Willi syndrome

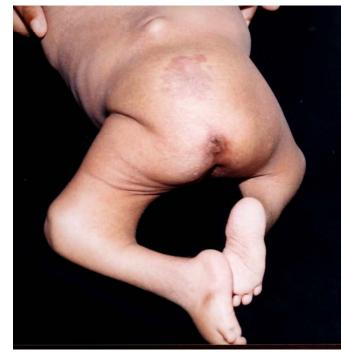

Infant of diabetic mother with caudal regression

Down syndrome

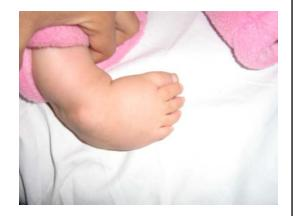

Club foot

 <u>Association</u>: An association is a group of anomalies that occur more frequently than would be expected by chance alone but that do not have a predictable pattern or unified etiology (e.g. VATER association).

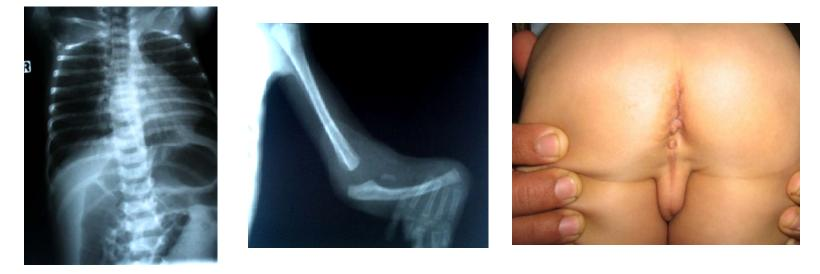

Vertebral anomalies, absence of radius & anal atresia as a part of VATER association VATER (VACTERL)= V: vertebral, A: anal anomalies, C: cardiac, TE: tracheoesophageal fistula, R: radial, renal anomalies, L: limb anomalies  <u>Deformation</u>: Distortion by a physical force of an otherwise normal structure. This could be due to uterine malformation, twins or oligohydramnios (e.g. contractures of limbs and talipes deformity.

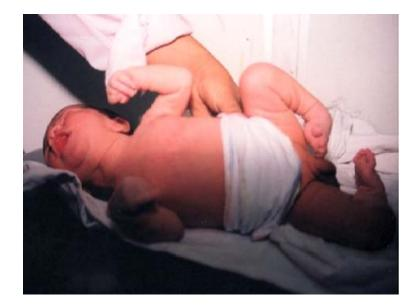

Multiple joint contractures (arthrogryposis)

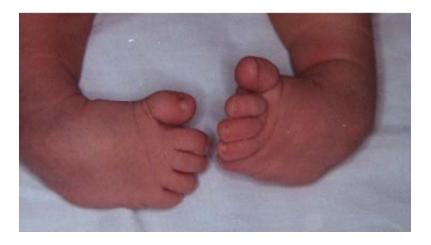

**Talipes deformity** 

 <u>Disruption</u>: Destruction of a tissue that was previously normal. Examples of disruptive agents include amniotic bands, local tissue ischemia or hemorrhage.

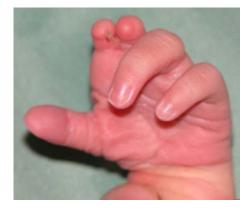

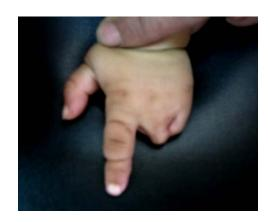

Congenital ring constrictions with amniotic bands

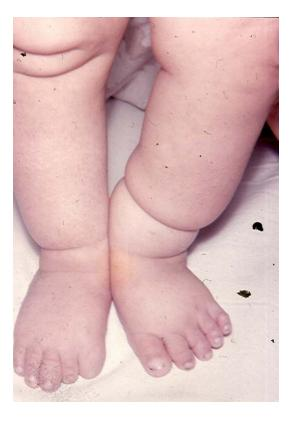

 <u>Dysplasia</u>: Abnormal cellular organization within tissue resulting in structural changes. For example within cartilage or bone in skeletal dysplasias (e.g. achondroplasia).

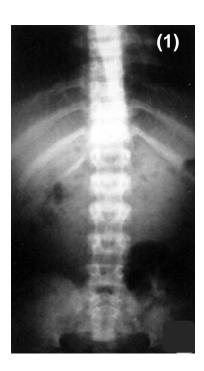

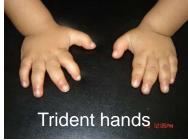

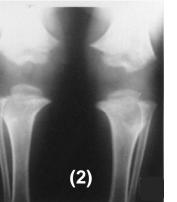

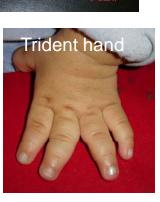

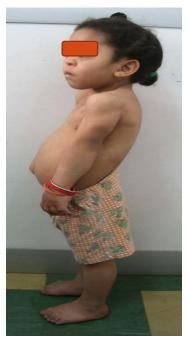

Characteristic features of achondroplasia

Radiological findings in achondroplasia: Loss of caudal widening (1), short long bones of lower limbs (2)

### **Impact of malformations**

- About 3% of all children born will have a significant congenital malformation.
- These congenital malformations are responsible for a large proportion of neonatal and infant deaths.
- They also account for about 30% of all admissions to pediatric hospitals.
- It is important to recognize both major and minor malformations as they may lead to the early detection and intervention of a genetic disorder.

# The difference between major and minor anomalies

- Major anomalies are severe, impair normal body function and require surgery for management (e.g. cleft palate, congenital heart disease.....).
- They may be isolated or multiple affecting different body systems.
- Minor anomalies are primarily of cosmetic significance (e.g. small ear, fifth finger clinodactyly....). They occur with variable frequencies in the normal population.

### **Significance of minor anomalies**

Occurrence of <i>single</i> minor anomaly	<ul><li><i>15%</i> of all newborns</li><li><i>3%</i> have an associated <i>major</i> anomaly</li></ul>
Occurrence of <i>two</i> minor anomalies	<i>Less</i> common <i>11%</i> have an associated <i>major</i> anomaly
Presence of <i>3 or more</i> minor anomalies	Unusual <i>1%</i> <i>90%</i> have an associated <i>major</i> anomaly
<i>42% of idiopathic MR</i> have <i>3 or more</i> anomalies	<i>80%</i> of which are <i>minor</i> anomalies
External minor anomalies in the <i>head</i> and neck region and the <i>hand</i>	Constitutes 71% of <i>minor</i> anomalies

### Approach to a dysmorphic individual

### I- Suspicion & Analysis

A genetic etiology should be suspected if the child has:

- Congenital anomalies (e.g major anomaly or > 2 minor anomalies)
- Growth deficit (e.g. short stature or failure to thrive)
- Developmental delay, mental deficit or developmental regression
- Failure to develop secondary sexual characteristics
- Ambiguous genitalia
- Funny looking kid (FLK)

### 1. History:

• Pedigree:

Consanguinity increases the risk for an autosomal recessive (AR) disorder

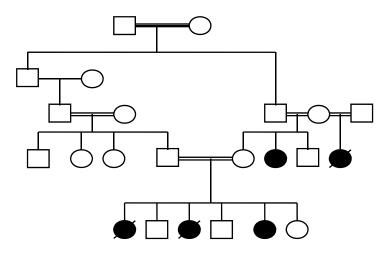

Family pedigree suggestive of an AR disorder

Male patient with similarly affected male siblings or maternal male relatives suggests X-linked disorder.

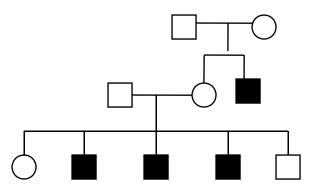

Family pedigree suggestive of an X-linked disorder

Vertical transmission suggests an autosomal dominant (AD) disorder, specially male to male transmission.

Family pedigree suggestive of an AD disorder

History of miscarriages, stillbirths or early neonatal deaths suggests the possibility of a parental balanced chromosome rearrangement.

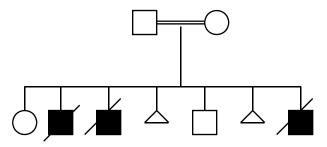

Family pedigree with multiple stillbirths and abortions

### • Pregnancy & family history:

- History of uterine malformations or oligohydramnios may suggest a possible aberrant force causing malformation.
- Abnormal fetal position or weak fetal movements suggest abnormal fetal tone.
- Placental morphology may give clue to the diagnosis (e.g. large placenta in Beckwith-Wiedemann syndrome).
- Birth measurements, as symmetrical intrauterine growth retardation (IUGR) suggests early onset whereas, asymmetrical IUGR suggests late onset.

- Environmental hazards for the fetus:
  - Infectious agents (e.g. viruses, bacteria, parasites...)
  - Physical agents (e.g. radiation, heat....)
  - Drugs & chemicals
  - Maternal factors (e.g. diabetes mellitus, hypertension, phenylketonuria.....)
- History of growth & Development
- **Previous investigations**

### 2. Physical examination:

### **General principles:**

- Determine if the feature is a major anomaly, minor anomaly or a normal variant.
- Compare with other family members.
- Anthropometric measurements should be used whenever possible to quantitatively identify abnormalities.
- The growth of different parts of the body and face can be measured and the degree of abnormality is established by calculating the difference between the finding and the appropriate terminal value of the normal range using age, sex and ethnic appropriate standards.

### Findings that suggest a possible underlying etiology: General

Short stature (height below -3SD) or tall stature (height above +3SD) (SD=standard deviation)

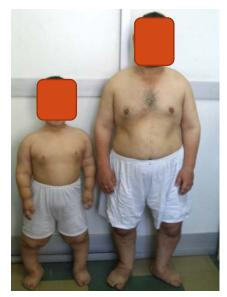

A short father & son with spondylo-epi-metaphyseal dysplasia

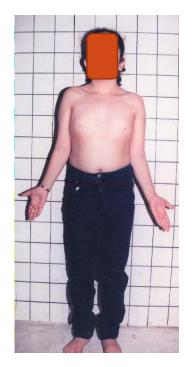

Short female with Turner syndrome

 Failure to thrive (height & weight below -3SD) or obesity (weight above +3SD)

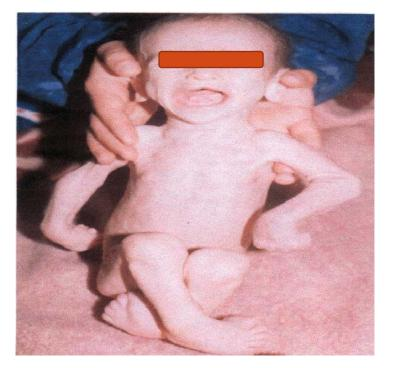

Failure to thrive

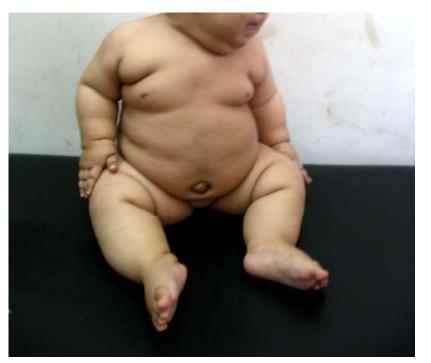

Obesity

### Specific organ anomalies

### Unusual head shape

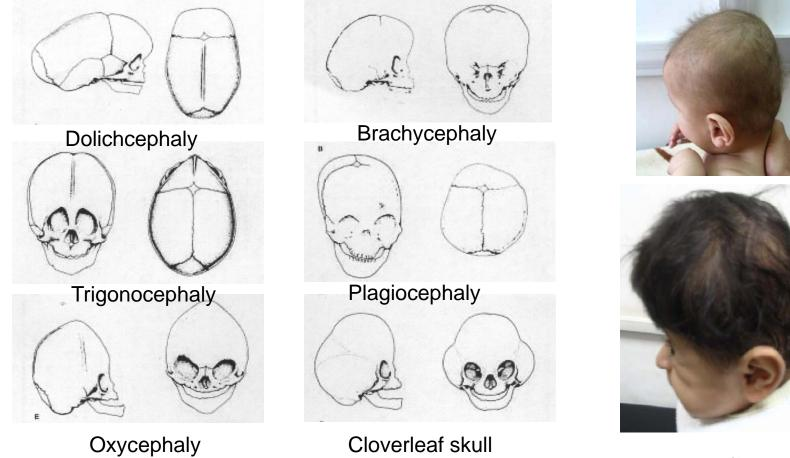

Brachycephaly (flat occiput)

#### Head circumference

e.g. small head "microcephaly" (head circumference below -3SD) or large head "macrocephaly") (HC above +3SD)

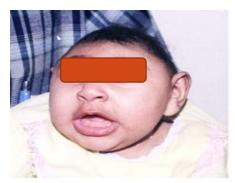

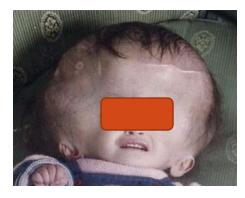

Microcephaly

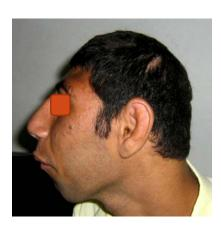

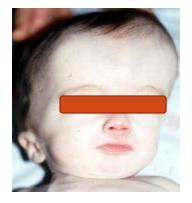

Macrocephaly (Hydrocephalus)

#### **Body proportions**

e.g. short spine, short limbs or long limbs...

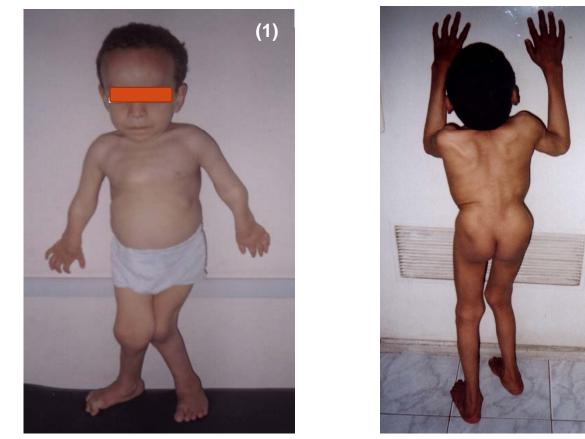

(2)

Disproportionate shortening in patients with mucopolysaccharidosis (1) & an autosomal recessive type of spondylo-epi-metaphyseal dysplasia (2)

### **Facial features**

• Eyebrows

e.g. Synophrys (fused eyebrows)

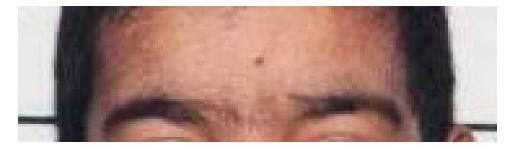

#### • Innercanthal distance

e.g. Hypotelorism (decreased inner canthal distance or hypertelorism (increased inner canthal distance)

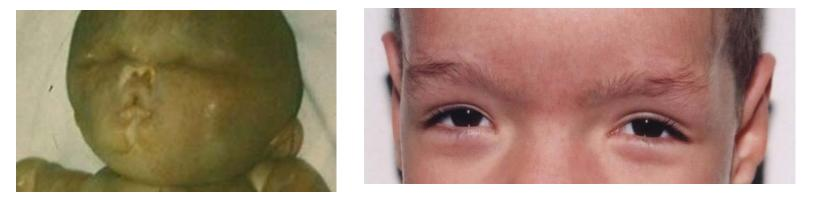

#### • Palpebral fissures (slanting)

Upslanting of palpebral fissures (e.g. Down syndrome)



or downslanting of palpebral fissures (e.g. Noonan syndrome & Rubinstein-Taybi sndrome)



### • Palpebral fissures (length)

Short palpebral fissures (the length of the palpebral fissure is usually equal to the distance between the two eyes i.e. innercanthal distance)

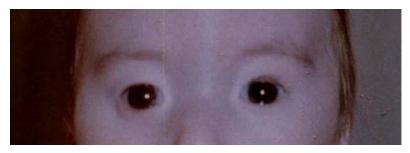

Blephrophimosis

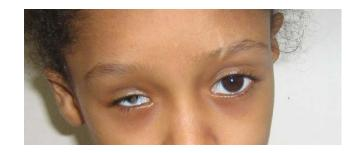

Unilateral microphthalmia (small eye)

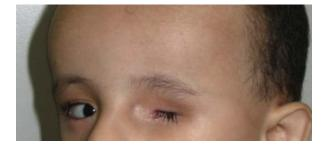

Unilateral anophthalmia (absent eye globe)

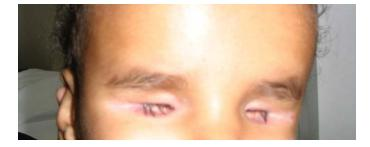

Bilateral anophthalmia

### • Eyes

e.g. corneal opacities, heterochromia or other eye abnormalities

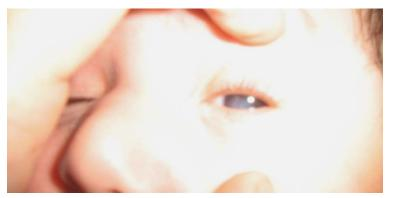

Corneal opacity

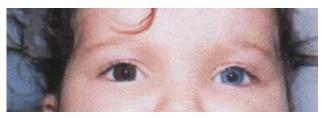

Heterochromia

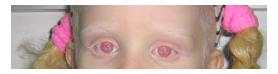

Albinism



Congenital glaucoma

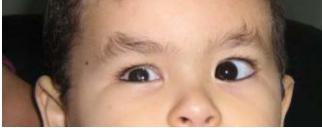

Squint

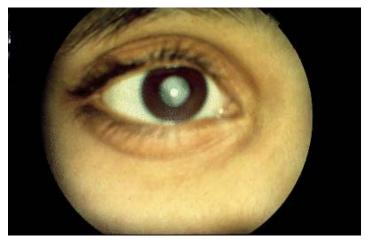

Cataract

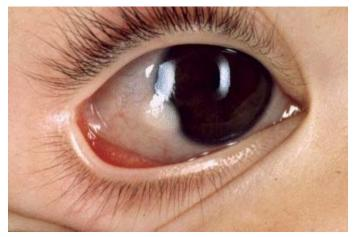

Epibulbar dermoid

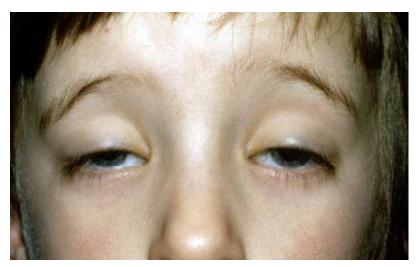

Bilateral ptosis of eyelids

#### Nose

Short or long nose (the nose is usually 2/3 - 3/4 the length of the distance between the nasal bridge and the upper lip)

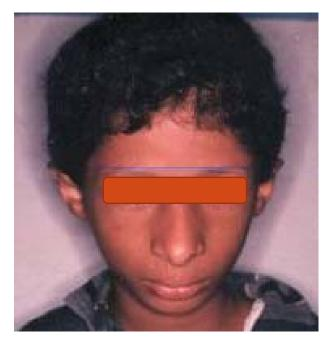

Long nose

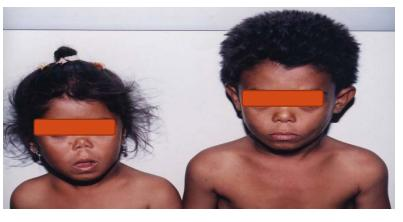

Short nose

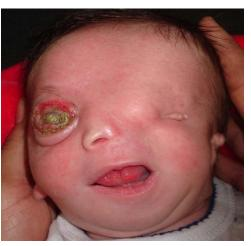

#### Heminasal aplasia

#### • Ears

Abnormal ear position (low-set, posteriorly rotated...). When drawing an imaginary line between the outer canthus and the occiput, usually 1/3 of the ear is above this line)

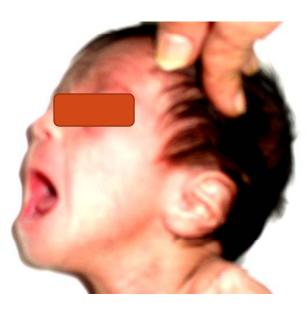

Low-set, posteriorly rotated ear

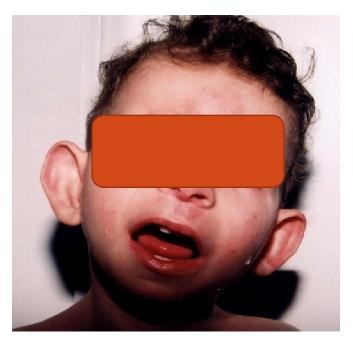

Low-set ears

#### Abnormal shape or size of the ears

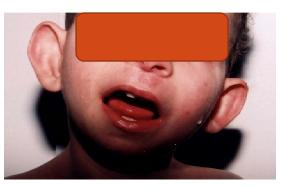

Cupped simple ears

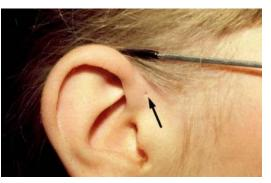

Preauricular pit

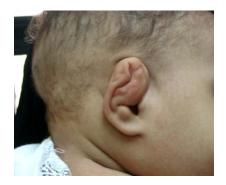

Cauliflower ears

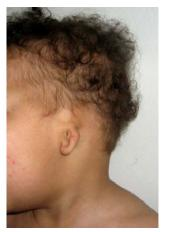

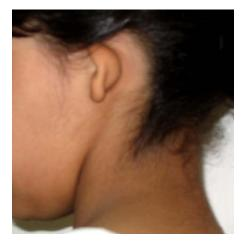

Microtia (small or dysplastic ears)

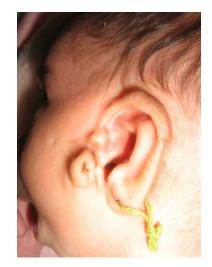

Preauricular skin tags

### • Mouth & lips

Abnormal lips (thin/full, tented, down turned, cleft), big or small mouth (macrostomia or microstomia)

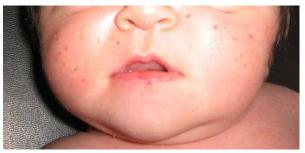

Thin tented lips

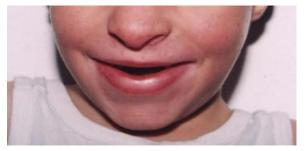

Thick patulous lips

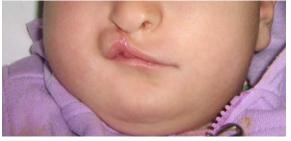

Cleft lip

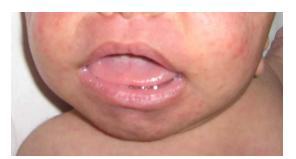

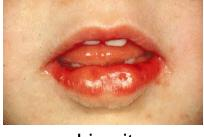

Lip pits

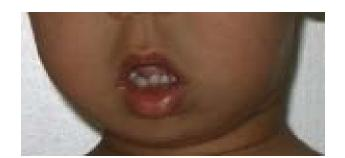

Microstomia

Macrostomia

## • Philtrum

## e.g. short, long or flat

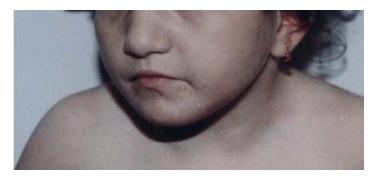

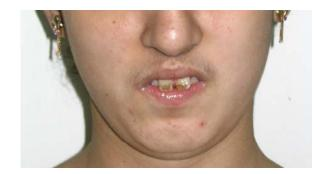

Short philtrum

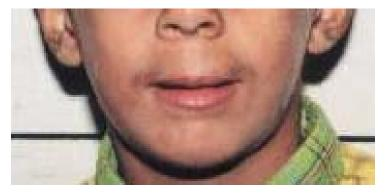

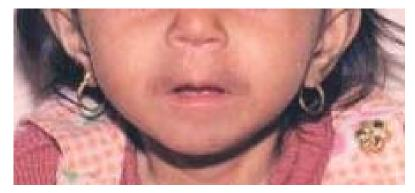

Long flat philtrum

Oral cavity, tongue, palate & mandible
Tongue (e.g. macroglossia, bifid tip...)
Palate (high arched or cleft)
Uvula (bifid or absent)
Prognathism, micrognathia (small mandible), pointed chin

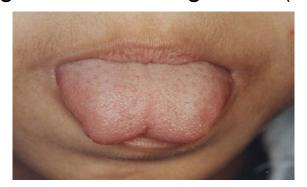

Macroglossia (large tongue) with bifid tip

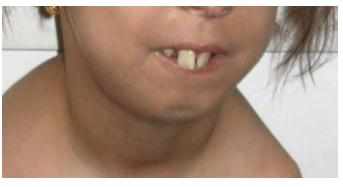

Micrognathia

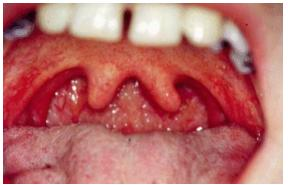

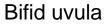

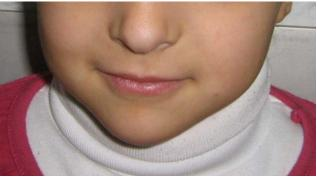

Pointed chin

### Hands & feet

Brachydactyly (short fingers or toes)

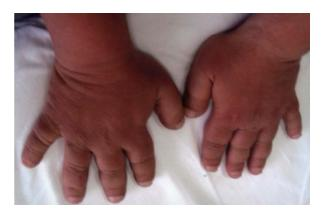

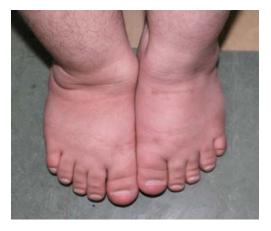

Arachnodactyly (long fingers or toes)

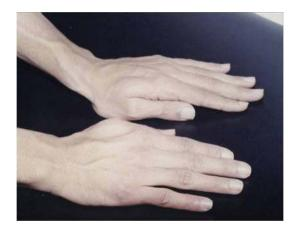

### Clinodactyly (incurved fingers, usually fifth finger)

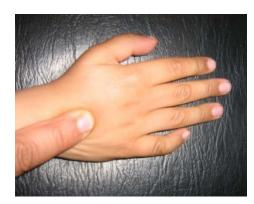

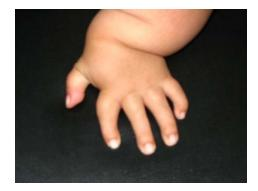

## Syndactyly (fusion of digits)

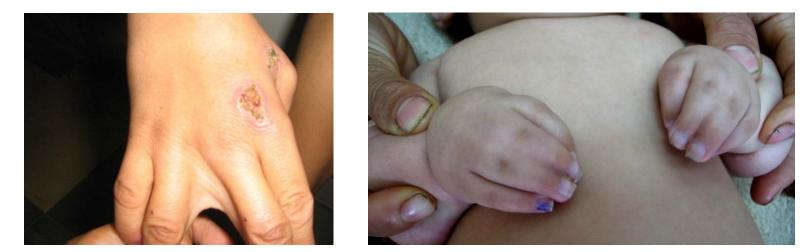

#### Reduction (absence) defect

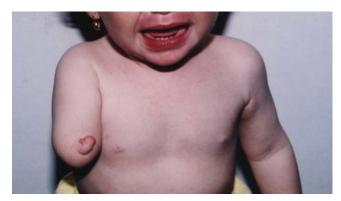

Hemimelia (absent forearm & hand))

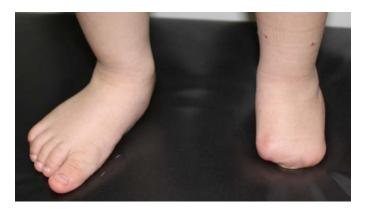

Ectrodactyly (absent toes)

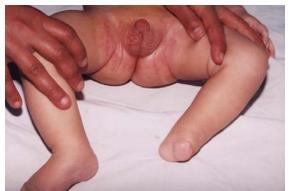

Apodia (absent foot)

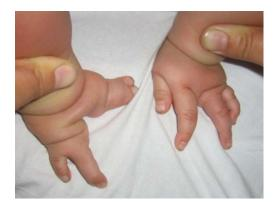

Axial hand reduction (split hands)

#### Polydactyly (preaxial, postaxial extra digits)

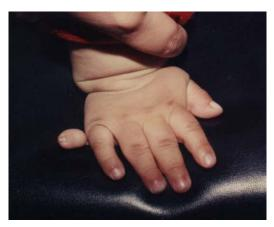

Postaxial polydactyly (pedunculated post minimus)

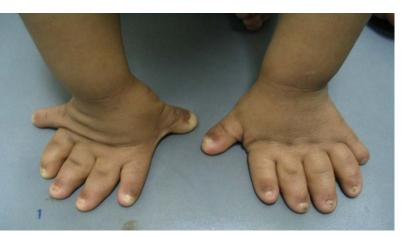

Complete postaxial polydactyly

Camptodactyly (contracture of fingers)

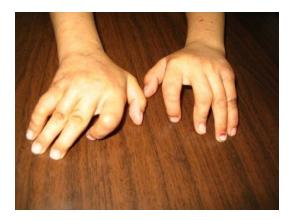

## Polysyndactyly (preaxial polydactyly with syndactyly)

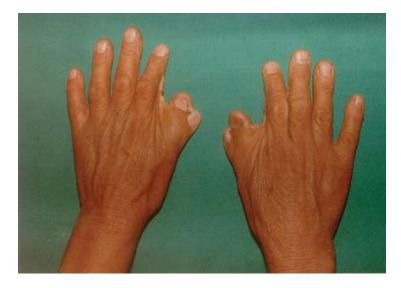

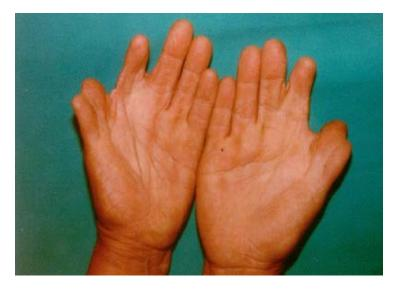

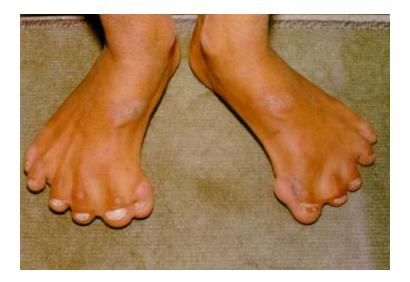

## Nails & dermatoglyphics

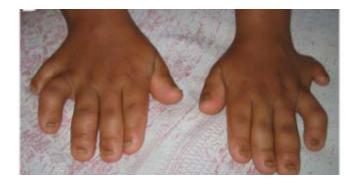

Dysplastic nails with polydactyly

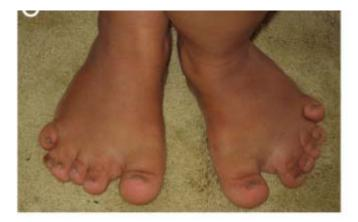

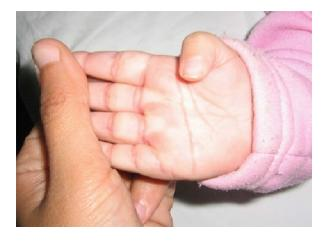

Simian crease

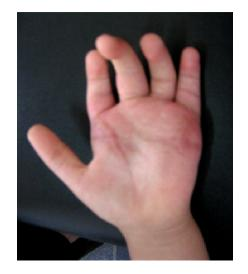

Abnormal flexion creases

### **Other limb anomalies**

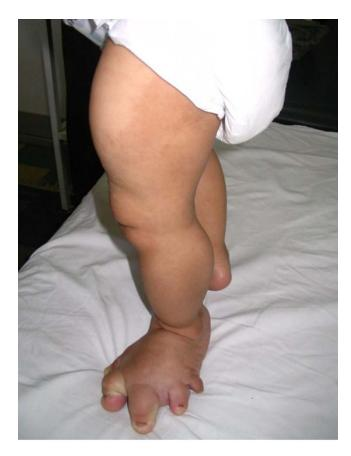

Macrodactyly (large digits)

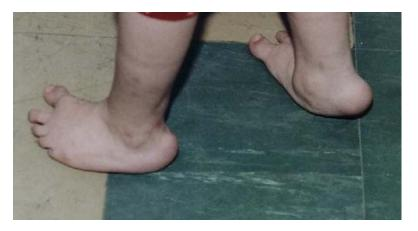

Rocker bottom feet with sandal gap between 1<sup>st</sup> & 2<sup>nd</sup> toes



Clasped thumb (adducted & flexed)

## <u>Skin</u>

e.g. pigmentation, scales, pterygium, appendages....

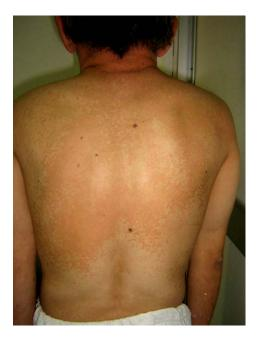

Areas of hyper & hypopigmentation of skin

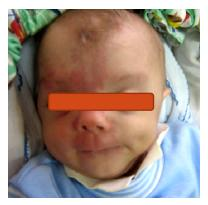

Facial hemangioma



Hypopigmented area on the forehead

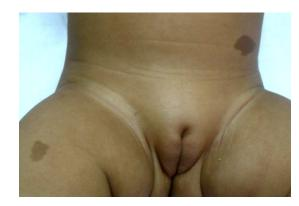

Café-au-lait spots

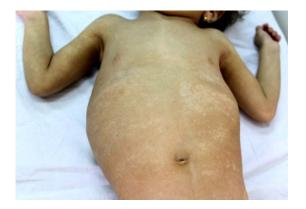

Generalized hypopigmentation

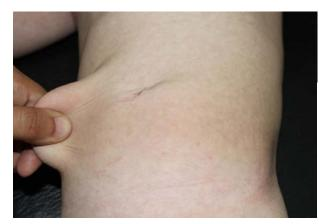

Hyper elasticity of skin

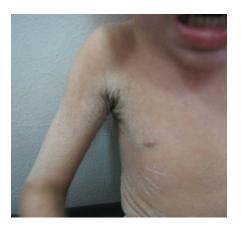

Dry scaly skin

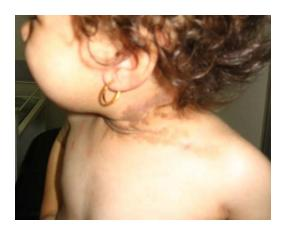

Skin nevus

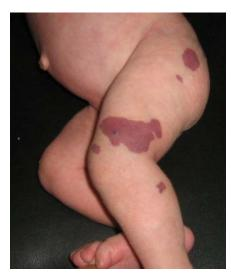

Hemihypertrophy with multiple skin nevi

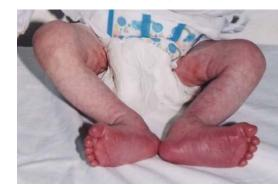

Cutis marmorata

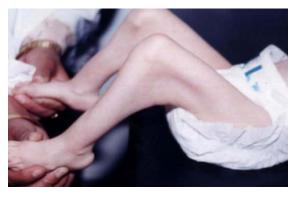

Knee pterygium

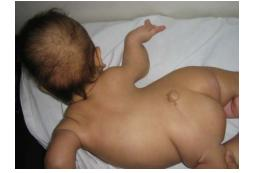

Skin appendages

## <u>Hair</u>

Abnormal amount of hair (alopecia, hirsutism, hypertrichosis)

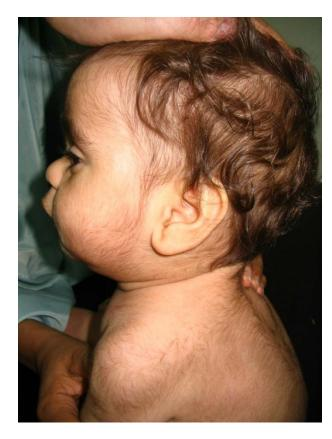

Generalized hirsutism

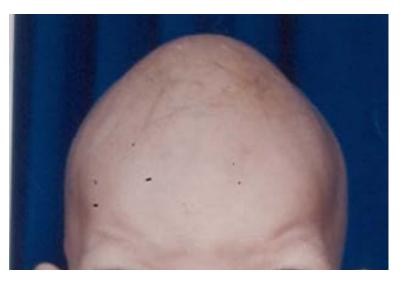

Alopecia

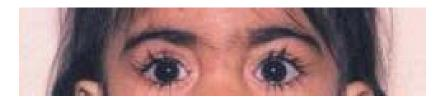

Hypertrichosis (long eye lashes) & synophros

Abnormal hair line (low hair line or receding hair line) Abnormal hair color (e.g. white forelock, albinism)

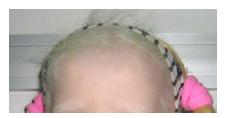

Receding anterior hair line with hair hypopigmentation

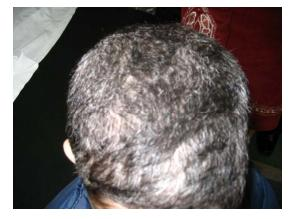

Hypopigmentation of hair as a part of vitiligo

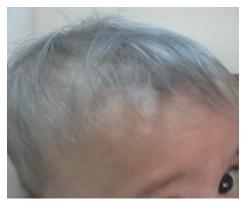

Silver colored hair



Anterior hair whorl

## <u>Neck</u>

e.g. short, webbed...

Webbed neck

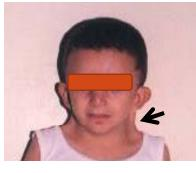

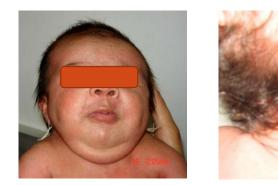

Short neck

### <u>Chest</u>

Abnormal chest shape (e.g. pectus carinatum, pectus excavatum, short sternum)

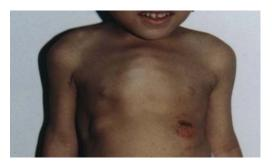

Pectus carinatum

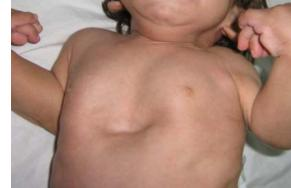

Pectus excavatum

## **Nipples**

## e.g. widely spaced, supernumerary, inverted....

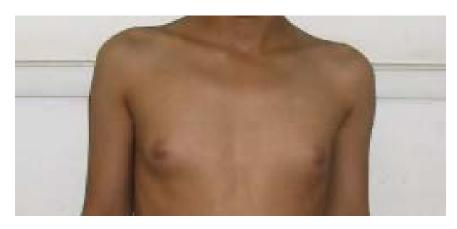

Widely spaced nipples

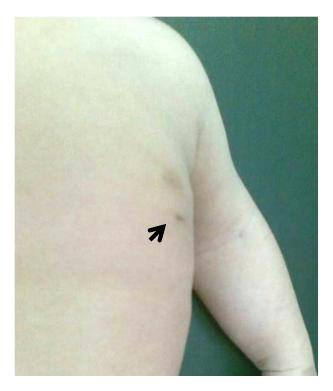

Supernumerary nipple

51

## <u>Spine</u>

# e.g. anencephaly, encephalocele, myelomeningeocele or stigmata of spina bifida

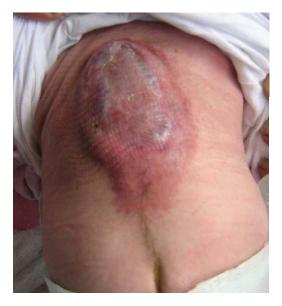

Myelomeningeocele

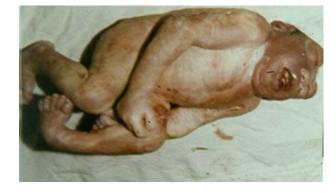

#### Anencephaly

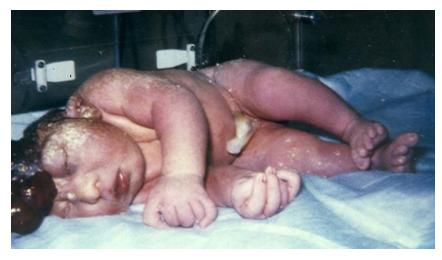

#### Encephalocele

## Abnormal joint shape or mobility

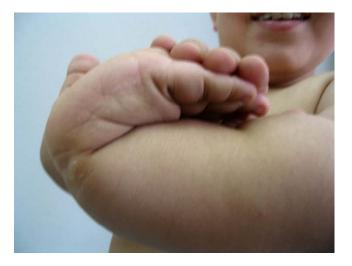

Hyper extensibility of wrist joint



Hyper extensibility of knee joint (genu recurvatum)

## Joint & bone deformities

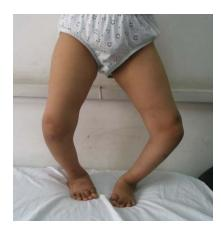

Bow knees

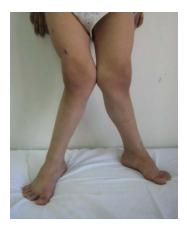

Knock knees

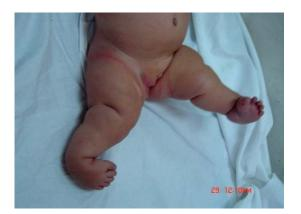

Knee joint dislocation

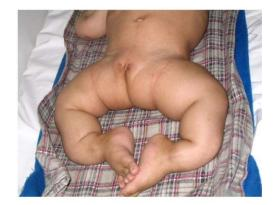

Multiple bony fractures & deformities

### <u>Abdomen</u>

Abdominal wall defects (omphalocele, gastroschisis) Hepatosplenomegaly Nephromegaly

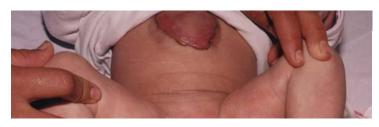

Gastroschisis

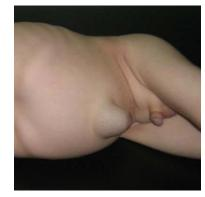

Umbilical hernia

Hepatosplenomegaly

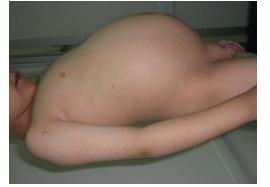

55

## <u>Genitalia</u>

e.g. ambiguous genitalia

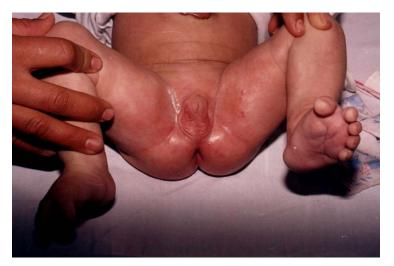

Micropenis

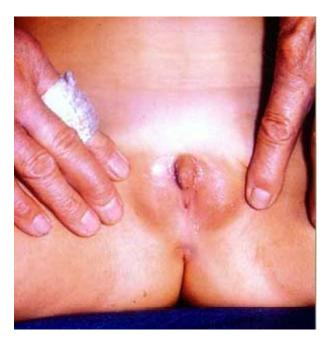

Clitromegaly 46,XX DSD

## **II- Confirmation of diagnosis:**

## Lab. tests:

- Indications for chromosome analysis:
  - Multiple congenital anomalies
  - Ambiguous genitalia
  - Developmental delay with major and/or minor anomalies
  - History of more than 2 miscarriages
- Indications for metabolic screening:
  - Metabolic disorders known to cause dysmorphism are lysosomal disorders, peroxisomal disorders and disorders of cholesterol synthesis
- Radiological examination for bony changes and neuroimaging of brain structures.

## **Clinical course**

Similarly affected family members

## **III- Intervention:**

## **Treatment:**

- Symptoms
- Underlying cause

## **Counselling:**

- Diagnosis, natural history, prognosis, management
- Recurrence risk
- Reproductive

## Follow-up:

- Identification and counselling of at risk family members
- Surveillance for complications
- Correction of diagnosis

## **Summary**

- A congenital anomaly or birth defect is an abnormality of structure or function that is present at birth.
- Birth defects may be mild or serious.
- The principles in dysmorphology include the determination of the underlying pathogenic mechanism and if it is a single system or multi-system defect.
- Accurate identification of a syndrome is a necessary prerequisite to providing a prognosis and plan of management for the affected infant as well as genetic counseling for the parents.

## Summary (Cont.)

- The first step towards an accurate diagnosis of a syndrome is by extensive phenotypic analysis.
- The severity and number of anomalies in a given syndrome vary from patient to patient.
- The number of malformation syndromes described is increasing everyday.
- It is better to refer to a clinical geneticist who is more familiar with these conditions, has access to specific laboratory studies, dysmorphology databases and is able to interpret the results and provide genetic counselling.

## **Useful Resources**

- Aase JM. Diagnostic Dysmorphology. Springer, 1990
- Jones KL. Smith's Recognizable Patterns of Human Malformations: Expert Consult Online and Print. 6<sup>th</sup> ed. Saunders, 2005
- Gorlin RJ, Cohen MMJr, Hennekam RCM. Syndromes of the Head and Neck (Oxford Monographs on Medical Genetics) 4<sup>th</sup> ed. Oxford University Press Inc. 2001
- Hall JG, Froster-Iskenius UG, Allanson JE. Handbook of Normal Measurements. Oxford: Oxford University Press, 1989
- Taybi H, Lachman RS. Radiology of syndomes. Metabolic Disorders and Skeletal Dysplasias. 5<sup>th</sup> ed. Mosby, 2006
- Temtamy SA, McKusick VA. (1978) The Genetics of Hand Malformations. NewYork, Alan R Liss, Inc. 1978
- Goh DLM. Approach to a dysmorphic Individual. Bulletin 17, MITA (P) No: 251/06/2000

## **Useful Resources**

- Literature search e.g. PubMed
- Database search:
  - OMIM: Online Mendelian Inheritance in Man, Centre for Medical Genetics, Johns-Hopkins University (Baltimore, M.D.) and the National Center for Biotechnology Information, National Library of Medicine (Bethesda, M.D.). <u>http://www//ncbi-nlm.nih.gov./OMIM/</u>.
  - LMD: London Medical Databases by Winter R & Baraitser M. info@Imdatabases.com
  - POSSUM: Murdoch Childrens Research Institute. <u>http://www.possum.net.au/</u>

NB: Most of the figures included in this presentation are from personal experience, few figures are retrieved from the internet.